



The Therapeutic Effect of PLAG against Oral Mucositis in Hamster and Mouse Model

Ha-Reum Lee^{1,2†}, Nina Yoo^{2†}, Joo Heon Kim³, Ki-Young Sohn², Heung-Jae Kim², Myung-Hwan Kim⁴, Mi Young Han⁵, Sun Young Yoon^{2*} and Jae Wha Kim^{1,6*}

¹Cell Factory Research Center, Division of Systems Biology and Bioengineering, Korea Research Institute of Bioscience and Biotechnology, Daejeon, South Korea, ²ENZYCHEM Lifesciences, Daejeon, South Korea, ³Department of Pathology, Eulji University School of Medicine, Daejeon, South Korea, ⁴Division of Gastroenterology, Department of Internal Medicine, University of Ulsan College of Medicine, Asan Medical Center, Seoul, South Korea, ⁵Ju-Sikyung Liveral Arts College, Pai Chai University, Daejeon, South Korea, ⁶Department of Functional Genomics, University of Science and Technology, Daejeon, South Korea

Chemotherapy-induced mucositis can limit the effectiveness of cancer therapy and

OPEN ACCESS

Edited by:

Charles A. Kunos, National Institutes of Health, USA

Reviewed by:

Vinay Sharma, University of the Witwatersrand, South Africa Wenyin Shi, Thomas Jefferson University, USA

*Correspondence:

Sun Young Yoon syyoon@enzychem.com; Jae Wha Kim wjkim@kribb.re.kr

[†]Ha-Reum Lee and Nina Yoo contributed equally to this work.

Specialty section:

This article was submitted to Radiation Oncology, a section of the journal Frontiers in Oncology

Received: 11 August 2016 Accepted: 14 September 2016 Published: 17 October 2016

Citation:

Lee H-R, Yoo N, Kim JH, Sohn K-Y, Kim H-J, Kim M-H, Han MY, Yoon SY and Kim JW (2016) The Therapeutic Effect of PLAG against Oral Mucositis in Hamster and Mouse Model. Front. Oncol. 6:209. doi: 10.3389/fonc.2016.00209 increase the risk of infections. However, no specific therapy for protection against mucositis is currently available. In this study, we investigated the therapeutic effect of PLAG (1-palmitoyl-2-linoleoyl-3-acetyl-rac-glycerol, acetylated diglyceride) in 5-fluorouracil (5-FU)-induced oral mucositis animal models. Hamsters were administered 5-FU (80 mg/kg) intraperitoneally on days 0, 6, and 9. The animals' cheek pouches were then scratched equally with the tip of an 18-gage needle on days 1, 2, and 7. PLAG was administered daily at 250 mg/kg/day. PLAG administration significantly reduced 5-FU/scratching-induced mucositis. Dramatic reversal of weight loss in PLAG-treated hamsters with mucositis was observed. Histochemical staining data also revealed newly differentiated epidermis and blood vessels in the cheek pouches of PLAG-treated hamsters, indicative of recovery. Whole blood analyses indicated that PLAG prevents 5-FU-induced excessive neutrophil transmigration to the infection site and eventually stabilizes the number of circulating neutrophils. In a mouse mucositis model, mice with 5-FU-induced disease treated with PLAG exhibited resistance to body-weight loss compared with mice that received 5-FU or 5-FU/scratching alone. PLAG also dramatically reversed mucositis-associated weight loss and inhibited mucositis-induced inflammatory responses in the tongue and serum. These data suggest that PLAG enhances recovery from 5-FU-induced oral mucositis and may therefore be a useful therapeutic agent for treating side effects of chemotherapy, such as mucositis and cachexia.

Keywords: PLAG, neutrophil, oral mucositis, chemotherapy, cachexia

INTRODUCTION

Oral mucositis is a common complication of chemotherapy and is often accompanied by erythema, ulceration, pain, weight loss, and delayed remission (1). Chemotherapy-induced mucositis occurs in 40–70% of patients and can limit the anticancer effects of chemotherapy, thus extending the therapeutic period and potentially reducing survival (2). Mucositis is defined as damage and inflammation in the mucous membranes lining the gastrointestinal tract (3). Chemotherapy can induce epithelial damage, which can then lead to a significant increase in inflammatory cytokine and chemokine secretion and activation of neutrophil extravasation (4). Neutrophils are the first leukocytes recruited to

1

infected tissue, where they function to eliminate pathogens (5). Neutrophils destroy pathogen cells *via* phagocytosis, degranulation, and the neutrophil extracellular trap (NET) (6, 7). Although neutrophils play a critical role in the innate immune system, excessive transmigration of neutrophils can result in neutropenia and severe inflammation in the host tissue (8). Mucositis may, therefore, limit the effectiveness of chemotherapy, resulting in an extension of the treatment period and perhaps a decrease in patient survival (9).

The anti-metabolite drug 5-fluorouracil (5-FU) is widely used for the treatment of solid tumors, including colorectal and breast cancers (10). 5-FU is an analog of uracil that non-specifically blocks DNA synthesis, thus inhibiting cell division (11). PLAG (1-palmitoyl-2-linoleoyl-3-acetyl-rac-glycerol) is an acetylated form of diacylglycerol and a mono-acetyl-diglyceride that was first isolated from the antlers of sika deer (12). PLAG can be chemically synthesized using glycerol, palmitic acid, and linoleic acid, and the synthetic form has been confirmed to be identical with the naturally isolated form (13). In a previous study, PLAG was shown to exert a therapeutic effect with pegfilgrastim to treat chemotherapy-induced neutropenia by modulating neutrophil transmigration (14). Because PLAG regulates neutrophil transmigration, we hypothesized that PLAG administration would ameliorate the sequelae associated with oral mucositis.

To characterize the effect of PLAG on oral mucositis, we established oral mucositis models in mice and hamsters in which the disease is induced by 5-FU administration and scratching of the cheek pouches and/or tongue with the tip of an 18-gage needle (15). The scratching increases the risk of infection and thus induces neutrophil recruitment into the inflamed tissues. Using these models, we found that PLAG administration significantly reduced the symptoms of oral mucositis. PLAG reversed the weight loss, ulceration, and severe inflammation associated with 5-FU/scratching-induced mucositis. These data indicate that PLAG could be therapeutically useful in reducing the complications associated with chemotherapy, such as oral mucositis and cachexia, and thus may be an excellent supplementary agent for anticancer therapy.

MATERIALS AND METHODS

Animal Experiments

Male Syrian Golden Hamsters were obtained from Japan SLC (Shizuoka Prefecture, Japan). The hamsters were 6 weeks old, weighed 120–140 g, and were maintained under specific pathogen-free conditions. BALB/c mice were obtained from Koatech Co. (Pyongtaek, Republic of Korea) and maintained under specific pathogen-free conditions. The mice were 6–8 weeks of age and weighed 20–22 g at the time of the experiments.

All animal experimental procedures were performed in accordance with the Guide for the Care and Use of Laboratory Animals (Institute of Laboratory Animal Resources).

Ethics Statement

All experiments were approved by the Institutional Review Committee for Animal Care and Use of KRIBB (Korea

Research Institute of Bioscience and Biotechnology, Daejeon, Republic of Korea).

Oral Mucositis Experimental Models

Hamsters were intraperitoneally administered 5-FU (Sigma Aldrich, MO, USA) at 80 mg/kg on days 0, 6, and 9. For the scratching group, hamsters were anesthetized with 2,2,2-tribromoethanol (150 mg/kg, Sigma Aldrich) by intraperitoneal injection, and then a 1-cm² area of each cheek pouch was scratched with the tip of an 18-gage needle (Koreavaccine, Aansan, Republic of Korea) at an equal force and depth on days 1, 2, and 7. The scratching was blinded to the treatment groups (n = 3 per group). PLAG (Enzychem Lifesciences Co., Daejeon, Republic of Korea) was then administered orally at 250 mg/kg/day.

Mice were intraperitoneally administered 5-FU (Sigma Aldrich) at 100 mg/kg on day 0. For the scratching group, mice were anesthetized with 2,2,2-tribromoethanol (150 mg/kg, Sigma Aldrich) by intraperitoneal injection, and then a 0.5-cm² area of the tongue was scratched using the tip of an 18-gage needle (Koreavaccine) at an equal force and depth on days 7 and 8. The scratching was blinded to the treatment groups (n = 5 per group). PLAG (Enzychem Lifesciences) was then administered orally at 250 mg/kg/day beginning on day 7.

Assessment of Mucositis

Mucositis was scored by a blinded investigator using published criteria based on the following parameters: erythema, vasodilation, erosion, bleeding, fibrosis, and ulcers (**Table 1**) (16).

Hematoxylin and Eosin Staining

Samples of cheek pouch tissue were obtained on day 13, fixed in 10% buffered formalin for 24 h, embedded in paraffin, and sectioned at a thickness of 4 μ m. The tissue sections were stained with hematoxylin and eosin (H&E), and the degree of inflammatory cell infiltration was assessed. Sections were observed under a light microscope (Olympus, Tokyo, Japan).

Peripheral Blood Analysis

For hamsters, whole blood was collected from the orbital sinuses using capillary tubes (Kimble Chase Life Science and Research Products LLC, FL, USA) and collection tubes (Greiner Bio-One International, Frickenhausen, Germany) containing K3E-K3EDTA. Blood cells were enumerated by CBC analysis using

Score	Parameter
0	Completely healthy cheek pouch with no erosion or vasodilatation
1	Presence of erythema, but no evidence of erosion in the cheek pouch
2	Severe erythema, vasodilation, and surface erosion
3	Formation of ulcers in one or more faces of the mucosa, but not affecting more than 25% of the surface area of the cheek pouch, as well as severe erythema and vasodilatation
4	Cumulative formation of ulcers of about 50% of the surface area o the cheek pouch
5	Complete ulceration of the cheek pouch mucosa, in which the fibrosis makes oral mucosa exposure difficult

a BC 5300 Mindray analyzer (Shenzhen Mindray Bio-medical Electronics, China).

ELISA

The concentrations of interleukin (IL)-6, tumor necrosis factor (TNF), and IL-1 β in the supernatant of homogenized tongue, and serum samples were measured using a mouse IL-6 ELISA kit, mouse TNF ELISA kit, and mouse IL-1 β ELISA kit (all from BD Bioscience, NJ, USA), respectively, according to the manufacturer's instructions. The cytokine levels were estimated by interpolation from a standard curve generated using an ELISA reader (Molecular Devices) at a wavelength of 450 nm.

Statistical Analyses

Statistical analyses were performed using paired Student's *t*-tests. Differences were considered statistically significant at p < 0.001, p < 0.01, and p < 0.05.

RESULTS

PLAG Alleviated the Symptoms of Severe Mucositis in the Hamster Model

To investigate whether PLAG has a therapeutic effect on 5-FU-induced mucositis in the hamster model, 5-FU was intraperitoneally administered on days 0, 6, and 9 (**Figure 1A**). The cheek pouches were scratched equally on days 1, 2, and 7, and PLAG was administered orally every day thereafter. To quantify the level of oral mucositis, the cheek pouches were isolated on day 13. The 5-FU/scratching group exhibited severe ulceration, fibrosis, and festering wounds (**Figure 1B**). PLAG treatment significantly decreased ulcer formation and diminished the degree of wound festering. No fibrosis was observed in the cheek pouches induced by 5-FU/scratching was ameliorated by PLAG administration, which significantly decreased the volume and weight of isolated pouches (**Figures 1C,D**). PLAG administration also had

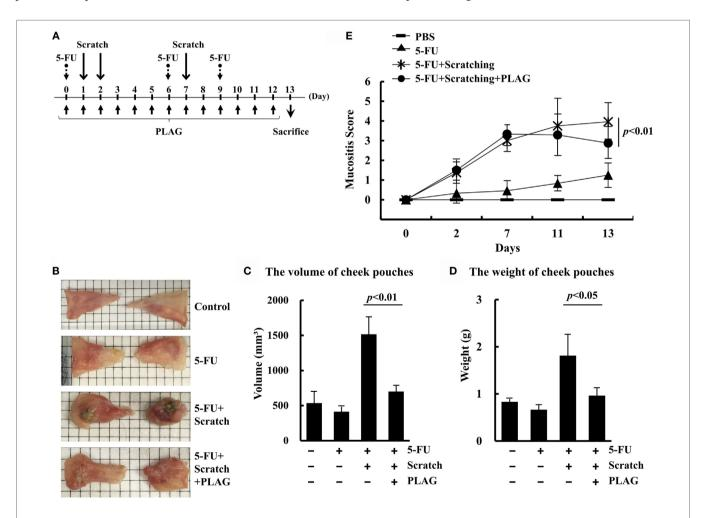

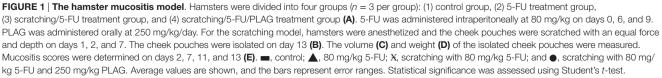

an effect on the mucositis score (**Figure 1E**). Compared with the 5-FU/scratching group, PLAG-treated hamsters exhibited a lower mucositis score (p < 0.01). These data indicate that PLAG has a significant therapeutic effect against chemotherapy-induced oral mucositis.

PLAG Administration Reversed Weight Loss in the Hamster Mucositis Model

Cancer patients usually experience a decline in body weight and difficulty in eating. This condition, known as cachexia, is associated with a poor therapeutic prognosis (17). To characterize the effect of PLAG on mucositis-associated cachexia, the body weight of hamsters was monitored. PLAG administration had a significant effect in preventing weight loss associated with 5-FU/scratching-induced mucositis (**Figure 2A**). By day 13, hamsters in the 5-FU/scratching group exhibited a 15% decline in body weight compared to controls (**Figure 2B**). Hamsters subjected to 5-FU/scratching and PLAG administration lost only 5% of their body weight. These results suggest that chemotherapy-associated cachexia may be prevented by PLAG administration.

PLAG Administration Suppressed Mucositis-Induced Inflammation in Hamsters

For histopathologic analysis, isolated hamster cheek pouches were stained with H&E. Hamsters in the 5-FU/scratching group exhibited dermal necrosis and severe fibrosis, with an increase in the thickness of the mucosal epidermis (**Figure 3**). Hamsters subjected to 5-FU/scratching and PLAG administration exhibited newly formed epidermis and blood vessels in the cheek pouches, indicative of recovery. These data also suggest that PLAG is useful for treating or preventing chemotherapy-induced oral mucositis.

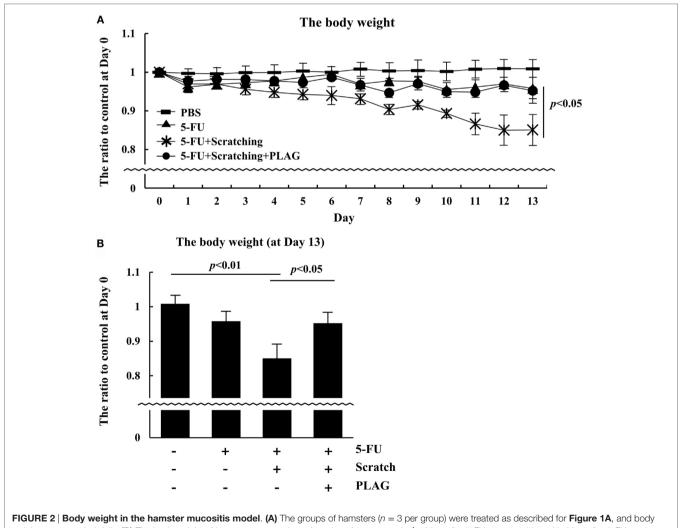

weight was recorded daily. (B) The body weight of hamsters was evaluated on day 13. , som trol; A, 80 mg/kg 5-FU; X, scratching with 80 mg/kg 5-FU; and , scratching with 80 mg/kg 5-FU and 250 mg/kg PLAG. Average values are shown, and the bars represent error ranges. Statistical significance was assessed using Student's *t*-test.

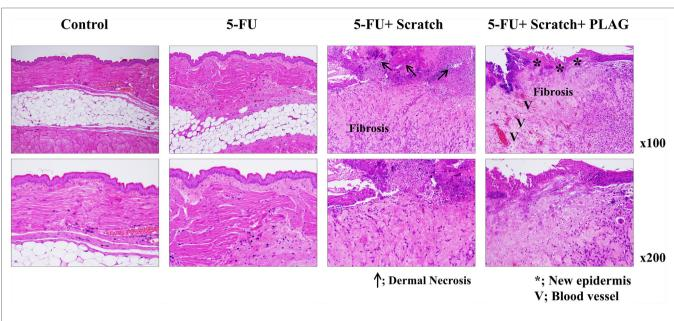

FIGURE 3 | Histopathologic analysis of hamster cheek pouches. The groups of hamsters were treated as described for Figure 1A. After 13 days, the cheek pouches were isolated and stained with H&E. Tissue sections were examined under a light microscope (100x and 200x). Representative images of the sections are presented.

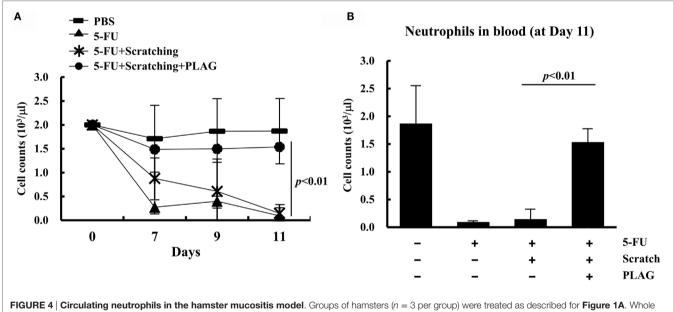

blood was collected, and the number of circulating neutrophils was determined on days 0, 7, 9, and 11 (A). Neutrophils were evaluated on day 11 (B). \blacksquare , control; \blacktriangle , 80 mg/kg 5-FU; X, scratching with 80 mg/kg 5-FU; and \bigcirc , scratching with 80 mg/kg 5-FU and 250 mg/kg PLAG. Average values were calculated. The bars represent error ranges. Statistical significance was assessed using Student's *t*-test.

PLAG Administration Prevented 5-FU-Induced Excessive Neutrophil Transmigration into Scratched Tissues in the Hamster Mucositis Model

Circulating blood cells were counted on days 7, 9, and 11. The neutrophil count was significantly reduced by 5-FU treatment

and steadily declined in hamsters subjected to 5-FU/scratching (**Figure 4A**). Hamsters that received PLAG with 5-FU/scratching had a greater number of neutrophils than hamsters treated with 5-FU alone or 5-FU/scratching alone. Moreover, the number of circulating neutrophils in 5-FU/scratching hamsters treated with PLAG was similar to that of control animals (**Figure 4B**). These findings indicate that PLAG plays a role in reversing the

decline in the number of circulating neutrophils associated with chemotherapy-induced neutropenia.

PLAG Administration Reversed Weight Loss and Cured Ulceration in the Mouse Mucositis Model

Treatment of hamster subjected to 5-FU/scratching with PLAG prevented the progression of oral mucositis. To investigate the therapeutic effect of PLAG in mice, the animals were administered 5-FU on day 0, and after 7 days, PLAG was orally administered with scratching of the tongue (**Figure 5A**). After scratching, the mice exhibited a rapid and significant loss of body weight (**Figure 5B**). However, in mice also treated with PLAG, the body weight returned to the control level by day 15 (**Figure 5C**).

Figure 5D shows that 5FU/scratching resulted in severe ulceration of the tongue. In PLAG-treated mice, however, the

scratching did not lead to ulceration. These data suggest that PLAG is a useful therapeutic agent for treating side effects of chemotherapy such as mucositis and cachexia.

PLAG Administration Diminished Mucositis-Induced Inflammatory Response in the Tongue and Serum of Mice

To determine whether PLAG has an anti-inflammatory effect in mice with oral mucositis, levels of various chemokines were measured in the supernatant of homogenized tongue tissue and serum. Levels of the representative inflammatory cytokine IL-6 increased as a result of 5-FU/scratching treatment but were significantly reduced in both the tongue (**Figure 6A**) and serum (**Figure 6B**) following PLAG administration. PLAG

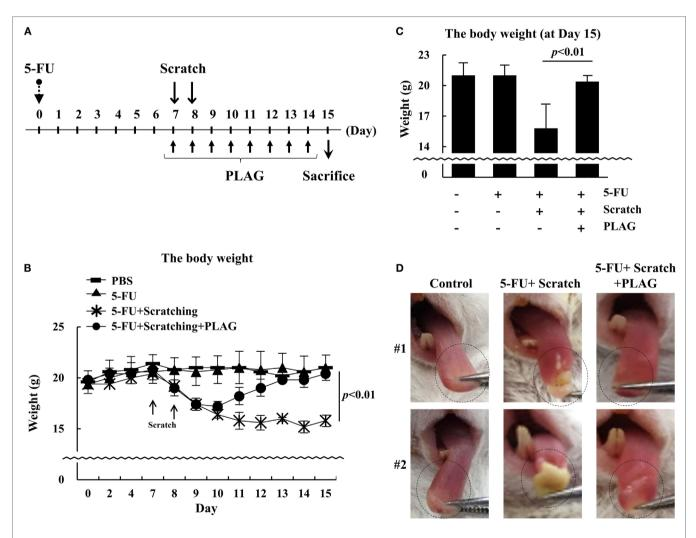

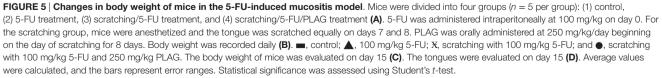

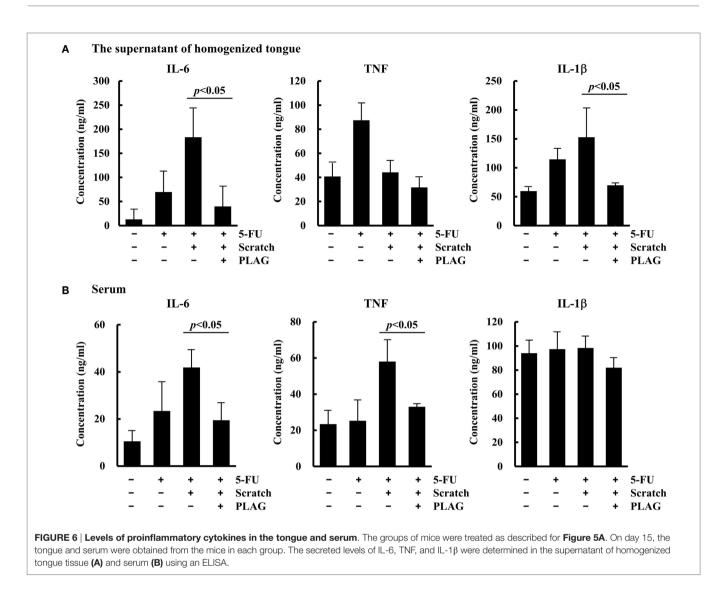

administration also resulted in decreases in the levels of TNF in the serum and IL-1 β in the tongue. These data indicate that PLAG plays an anti-inflammatory role and could therefore be a useful therapeutic agent for treating mucositis-associated inflammation.

DISCUSSION

We previously reported that PLAG administration efficiently blocks neutrophil extravasation and increases the number of circulating neutrophils when used with pegfilgrastim during gemcitabine treatment (14). These data suggest that PLAG exerts a therapeutic effect with pegfilgrastim on chemotherapy-induced neutropenia by regulating neutrophil transmigration. In cancer patients, inflammation is regarded as a critical factor indicative of tumor malignancy or chronic inflammation-induced sepsis (18, 19). To characterize the effect of PLAG on the severity of inflammation associated with chemotherapy, mucositis indexes were evaluated in the induced oral mucositis hamster and mouse models. As shown in **Figure 1**, mucositis scores and the volume and weight of cheek pouches in the animals subjected to 5-FU/ scratching treatment were increased and significantly decreased, respectively, following PLAG administration. This indicates that neutrophil activation for transmigration is induced by 5-FU/ scratching treatment and could result in increased neutrophil infiltration with subsequent formation of ulcers (i.e., mucositis). Moreover, histochemical staining data showed that the dermal necrosis induced by 5-FU/scratching was alleviated by PLAG administration (**Figure 3**). PLAG, therefore, appears to block neutrophil recruitment and minimize the mucositis burden by preventing excessive neutrophil transmigration into the scratched tissues.

Cachexia is a complication associated with both cancer chemotherapy and mucositis. Tumor-induced inflammatory molecules can affect host metabolism, leading to apoptosis (20). Although the incidence of cachexia is high in cancer patients, there is no specific medicine available for treating the condition. PLAG has the potential to not only prevent the weight loss induced by mucositis but also to promote the recovery of lost body weight (**Figures 2** and **5**). Both the viability and ease of movement in PLAG-treated mice was much better than that of mice subjected to 5-FU/scratching alone. Further studies are needed to reveal how PLAG affects metabolism and physical activity.

A direct association exists between inflammation and the acceleration of cancer malignancy and neutrophil transmigration following chemotherapy (18, 19). Mice treated with 5-FU exhibited diarrhea associated with the significant increases in colon chemokine levels, including levels of CXCL1, 2, and 3 as well as neutrophil recruitment (21). The biomarker for cachexia also included inflammatory cytokines (22). We found that PLAG reduced lipopolysaccharide-induced myeloperoxidase activity and neutrophilic inflammation-related gene expression in an acute lung injury mouse model (data not shown). In this study, we verified that PLAG plays an anti-inflammatory role in chemotherapy-induced oral mucositis and, subsequently, promotes the healing of ulceration and reduces inflammation (Figures 1 and 5). PLAG administration also significantly reduced the expression of inflammatory cytokines (IL-6, TNF, and IL-1β) induced by 5-FU/scratching in the tongue and serum in the mouse model (Figure 6). These data demonstrate that PLAG exerts an antiinflammatory effect in the induced oral mucositis hamster and

REFERENCES

- Mead GM. Management of oral mucositis associated with cancer chemotherapy. Lancet (2002) 359(9309):815–6. doi:10.1016/S0140-6736(02)07960-6
- Sonis S, Kunz A. Impact of improved dental services on the frequency of oral complications of cancer therapy for patients with non-head-and-neck malignancies. Oral Surg Oral Med Oral Pathol (1988) 65(1):19–22. doi:10.1016/0030-4220(88)90184-3
- Sonis ST, Fey EG. Oral complications of cancer therapy. Oncology (Williston Park) (2002) 16(5):680–6.
- Scully C, Epstein J, Sonis S. Oral mucositis: a challenging complication of radiotherapy, chemotherapy, and radiochemotherapy. Part 2: diagnosis and management of mucositis. *Head Neck* (2004) 26(1):77–84. doi:10.1002/ hed.10326
- Bian Z, Guo Y, Ha B, Zen K, Liu Y. Regulation of the inflammatory response: enhancing neutrophil infiltration under chronic inflammatory conditions. *J Immunol* (2012) 188(2):844–53. doi:10.4049/jimmunol.1101736
- Brinkmann V, Reichard U, Goosmann C, Fauler B, Uhlemann Y, Weiss DS, et al. Neutrophil extracellular traps kill bacteria. *Science* (2004) 303(5663):1532–5. doi:10.1126/science.1092385
- Urban CF, Ermert D, Schmid M, Abu-Abed U, Goosmann C, Nacken W, et al. Neutrophil extracellular traps contain calprotectin, a cytosolic protein complex involved in host defense against *Candida albicans. PLoS Pathog* (2009) 5(10):e1000639. doi:10.1371/journal.ppat.1000639
- Fritz J, Muller F, Mayhew SG. Electron-nuclear double resonance study of flavodoxin from *Peptostreptococcus elsdenii*. *Helv Chim Acta* (1973) 56(7):2250–4. doi:10.1002/hlca.19730560713
- Barrett AP. A long-term prospective clinical study of oral complications during conventional chemotherapy for acute leukemia. Oral Surg Oral Med Oral Pathol (1987) 63(3):313–6. doi:10.1016/0030-4220(87)90196-4
- Longley DB, Harkin DP, Johnston PG. 5-fluorouracil: mechanisms of action and clinical strategies. Nat Rev Cancer (2003) 3(5):330–8. doi:10.1038/nrc1074
- Sonis ST, Tracey C, Shklar G, Jenson J, Florine D. An animal model for mucositis induced by cancer chemotherapy. *Oral Surg Oral Med Oral Pathol* (1990) 69(4):437–43. doi:10.1016/0030-4220(90)90376-4
- Yang HO, Kim SH, Cho SH, Kim MG, Seo JY, Park JS, et al. Purification and structural determination of hematopoietic stem cell-stimulating monoacetyldiglycerides from *Cervus nippon* (deer antler). *Chem Pharm Bull (Tokyo)* (2004) 52(7):874–8. doi:10.1248/cpb.52.874
- Yang HO, Park JS, Cho SH, Yoon JY, Kim MG, Jhon GJ, et al. Stimulatory effects of monoacetyldiglycerides on hematopoiesis. *Biol Pharm Bull* (2004) 27(7):1121–5. doi:10.1248/bpb.27.1121

mouse models. Therefore, PLAG could be a useful adjuvant for treating chemotherapy-induced side effects *via* modulation of neutrophil migration.

AUTHOR CONTRIBUTIONS

JWK and SY designed the project and prepared the manuscript. H-RL and NY performed in vivo assay, ELISA assay, and data collection. The manuscript was completed by H-RL. IHC were performed and analyzed by JHK. Experiments for functional analysis were analyzed by K-YS, H-JK, and M-HK. MYH analyzed the result of animal experiment and provided scientific expertise. All authors discussed the results and commented on the manuscript.

FUNDING

This work was supported by the KRIBB Research Initiative Program (KGM5251611), grants (IGM0121611 and IGM0131611) from ENZYCHEM Lifesciences, and a grant (KDDF-201410-10) by Korean Drug Development Fund (KDDF).

- Yoo N, Lee HR, Shin SH, Sohn KY, Kim HJ, Han YH, et al. PLAG (1-palmitoyl-2-linoleoyl-3-acetyl-rac-glycerol) augments the therapeutic effect of pegfilgrastim on gemcitabine-induced neutropenia. *Cancer Lett* (2016) 377(1):25–31. doi:10.1016/j.canlet.2016.04.025
- Tanideh N, Tavakoli P, Saghiri MA, Garcia-Godoy F, Amanat D, Tadbir AA, et al. Healing acceleration in hamsters of oral mucositis induced by 5-fluorouracil with topical *Calendula officinalis*. Oral Surg Oral Med Oral Pathol Oral Radiol (2013) 115(3):332–8. doi:10.1016/j.0000.2012.08.450
- Sonis ST, Peterson RL, Edwards LJ, Lucey CA, Wang L, Mason L, et al. Defining mechanisms of action of interleukin-11 on the progression of radiation-induced oral mucositis in hamsters. *Oral Oncol* (2000) 36(4):373–81. doi:10.1016/S1368-8375(00)00012-9
- Fearon K, Arends J, Baracos V. Understanding the mechanisms and treatment options in cancer cachexia. Nat Rev Clin Oncol (2013) 10(2):90–9. doi:10.1038/ nrclinonc.2012.209
- Balkwill F, Mantovani A. Inflammation and cancer: back to Virchow? Lancet (2001) 357(9255):539–45. doi:10.1016/S0140-6736(00)04046-0
- Mantovani A, Allavena P, Sica A, Balkwill F. Cancer-related inflammation. Nature (2008) 454(7203):436–44. doi:10.1038/nature07205
- Argiles JM, Busquets S, Stemmler B, Lopez-Soriano FJ. Cancer cachexia: understanding the molecular basis. *Nat Rev Cancer* (2014) 14(11):754–62. doi:10.1038/nrc3829
- Sakai H, Sagara A, Matsumoto K, Jo A, Hirosaki A, Takase K, et al. Neutrophil recruitment is critical for 5-fluorouracil-induced diarrhea and the decrease in aquaporins in the colon. *Pharmacol Res* (2014) 87:71–9. doi:10.1016/ j.phrs.2014.05.012
- Argiles JM, Busquets S, Toledo M, Lopez-Soriano FJ. The role of cytokines in cancer cachexia. *Curr Opin Support Palliat Care* (2009) 3(4):263–8. doi:10.1097/SPC.0b013e3283311d09

Conflict of Interest Statement: The authors declare that the research was conducted in the absence of any commercial or financial relationships that could be construed as a potential conflict of interest.

Copyright © 2016 Lee, Yoo, Kim, Sohn, Kim, Kim, Han, Yoon and Kim. This is an open-access article distributed under the terms of the Creative Commons Attribution License (CC BY). The use, distribution or reproduction in other forums is permitted, provided the original author(s) or licensor are credited and that the original publication in this journal is cited, in accordance with accepted academic practice. No use, distribution or reproduction is permitted which does not comply with these terms.